CAS CONCRET: COMPLICATIONS



GROUPE HOSPITALIER MUTUALISTE de Grenoble
Camille HUC, IDE en salle de cathé

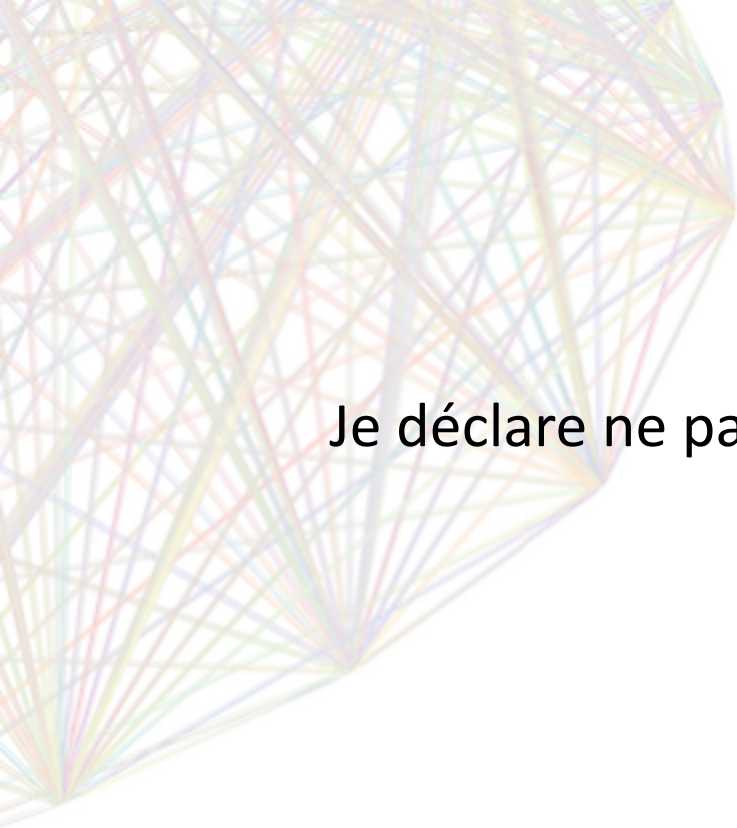

Je déclare ne pas avoir de conflits d'intérêts en lien avec cette présentation

Présentation clinique

- Mr S. 62ans
- FDR: dyslipidémie, tabac actif, surpoids
- NSTEMI Troponin + / H+22
- hypokinésie inférieure et inféro-latérale avec extension VD

Coro : occlusion thrombotique Timi 0 CD proximale

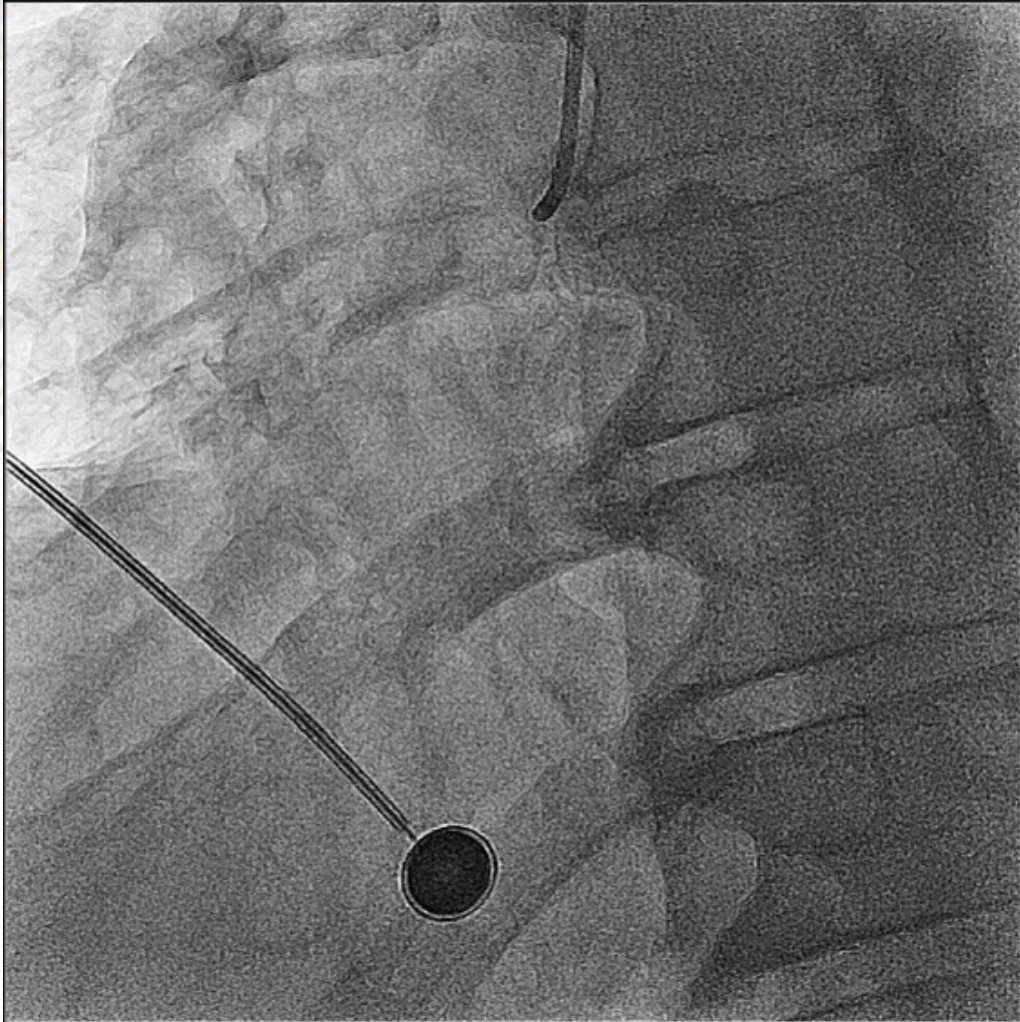

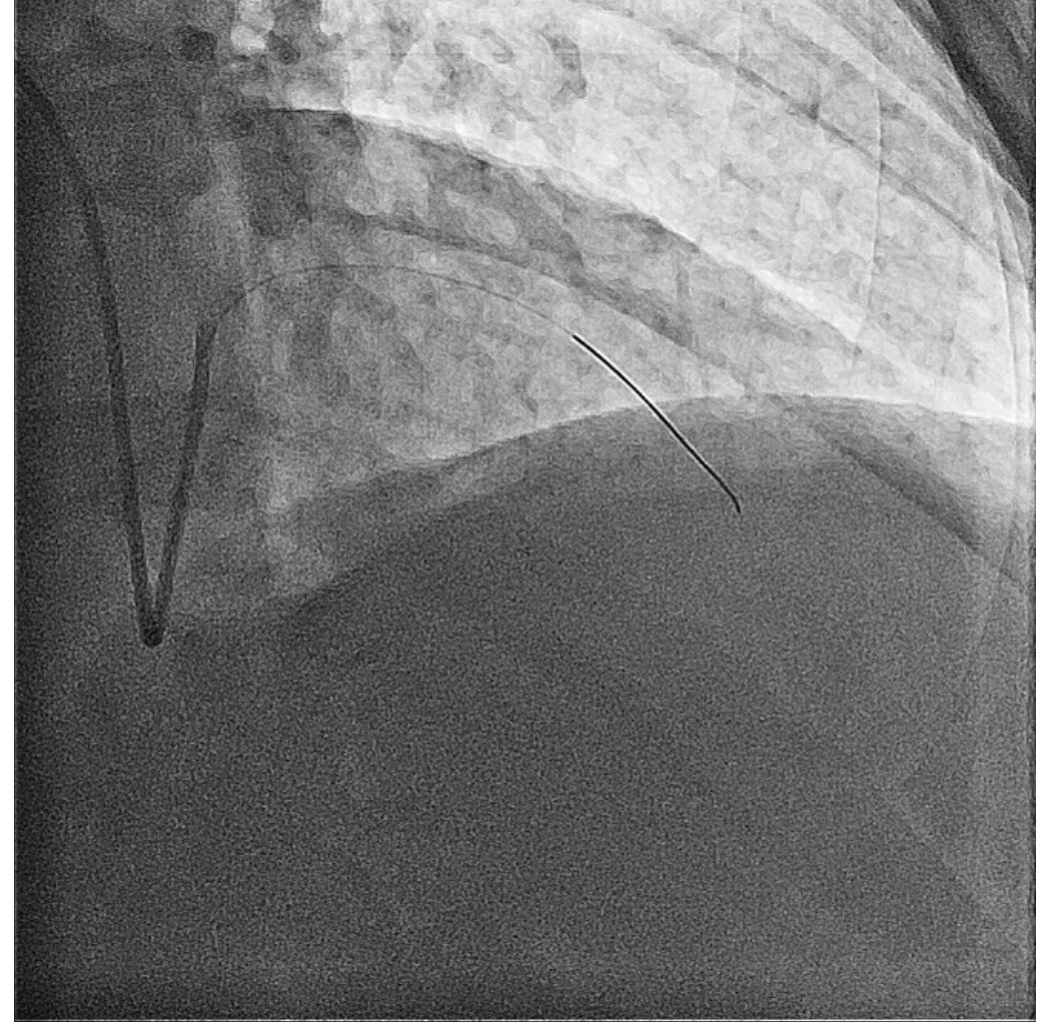

Passage du guide + prédilatation, TIMI 2 avec embolisations distales

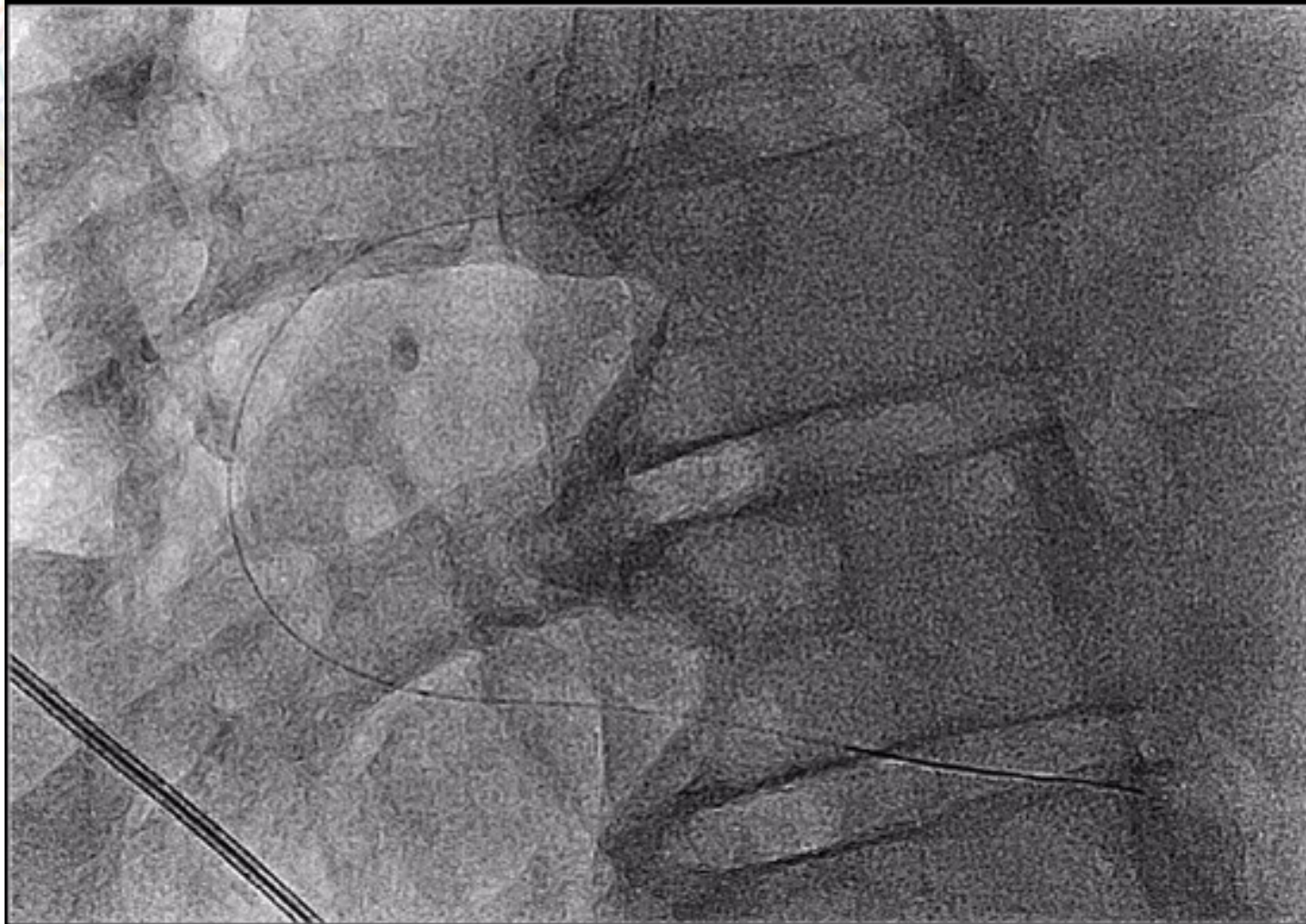

Stimulation sur guide après pause ECG sur injection adénosine

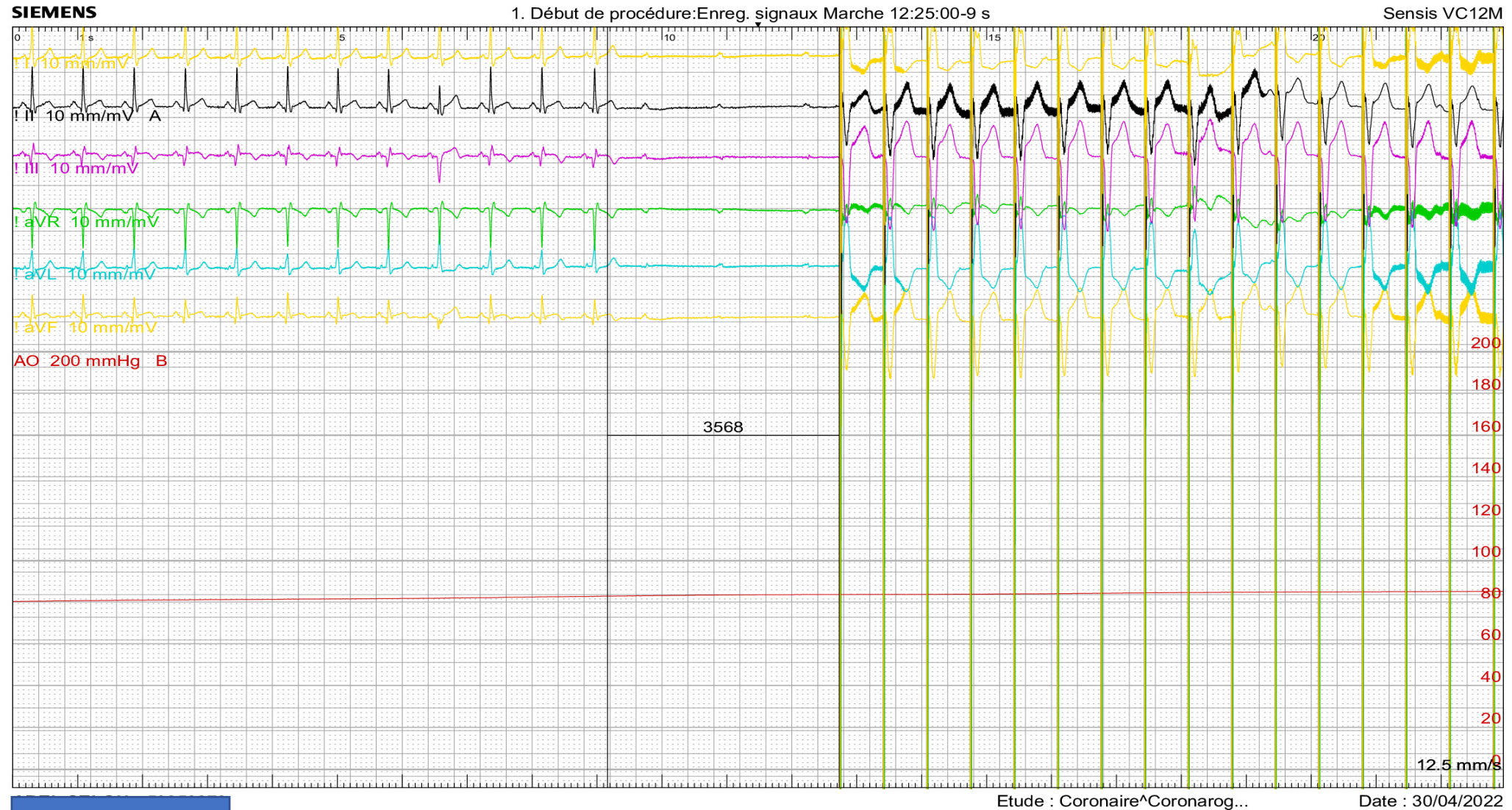

- CEE sur FV post revascularisation

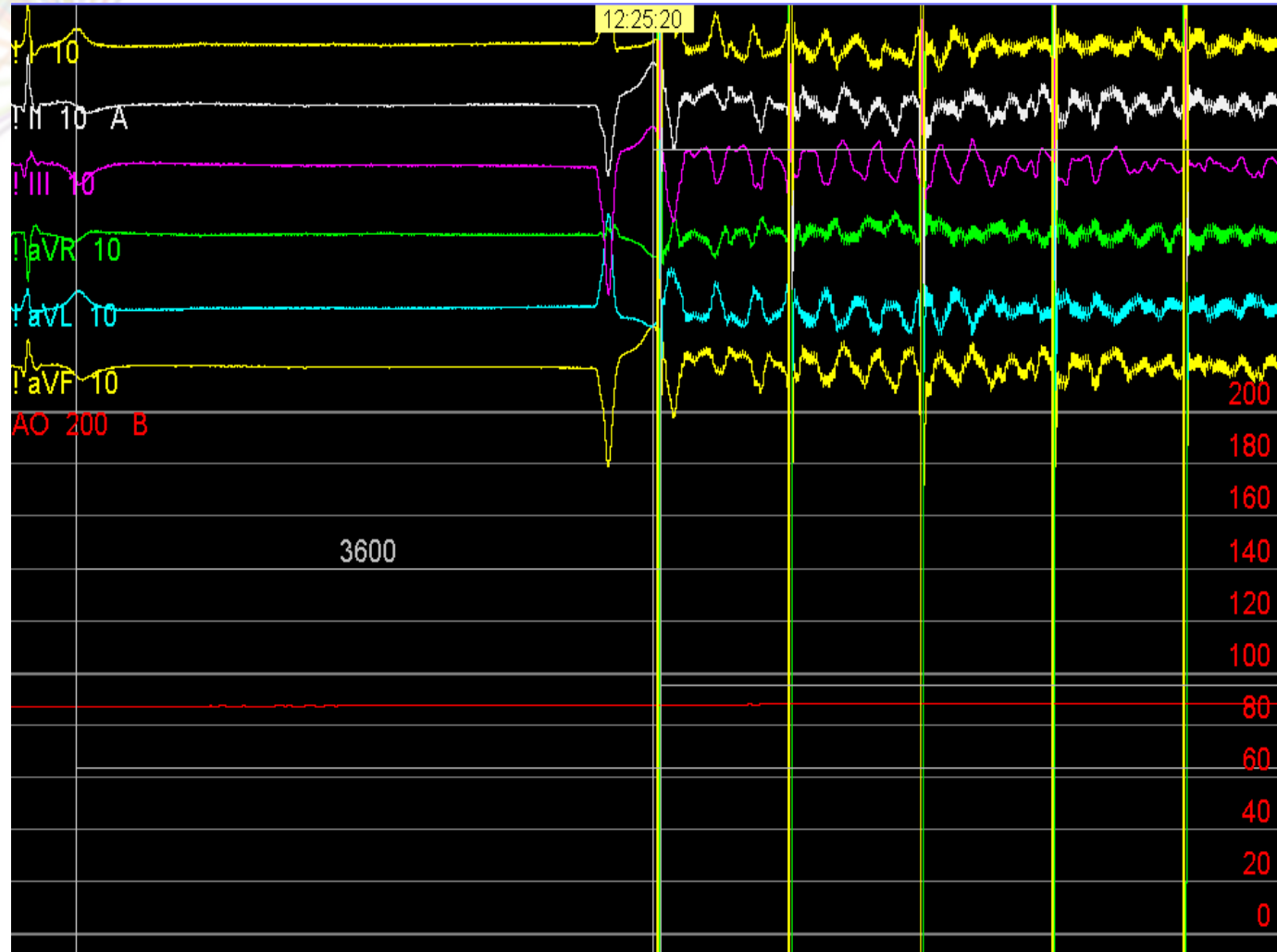

- CEE sur FV post revascularisation



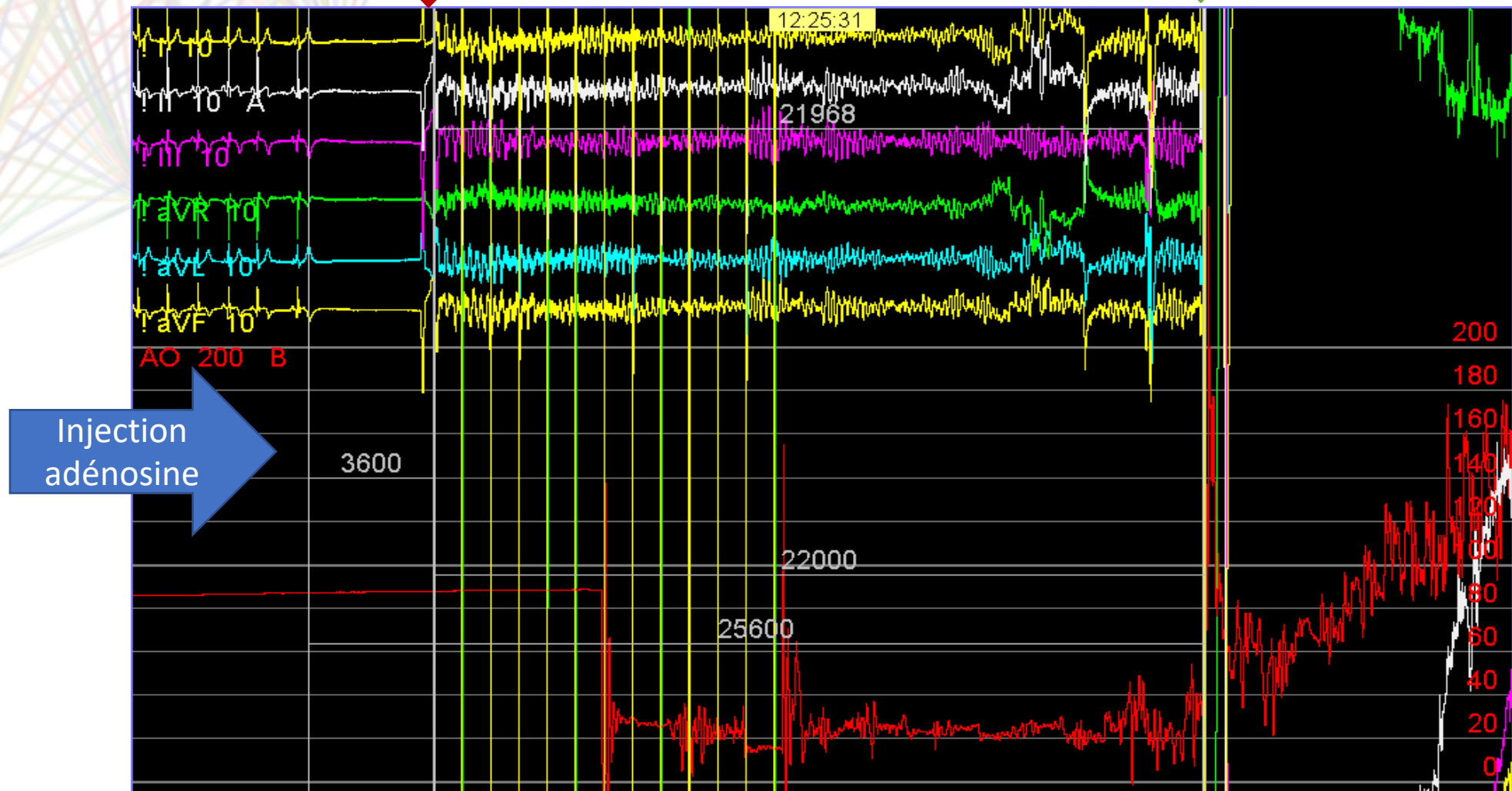

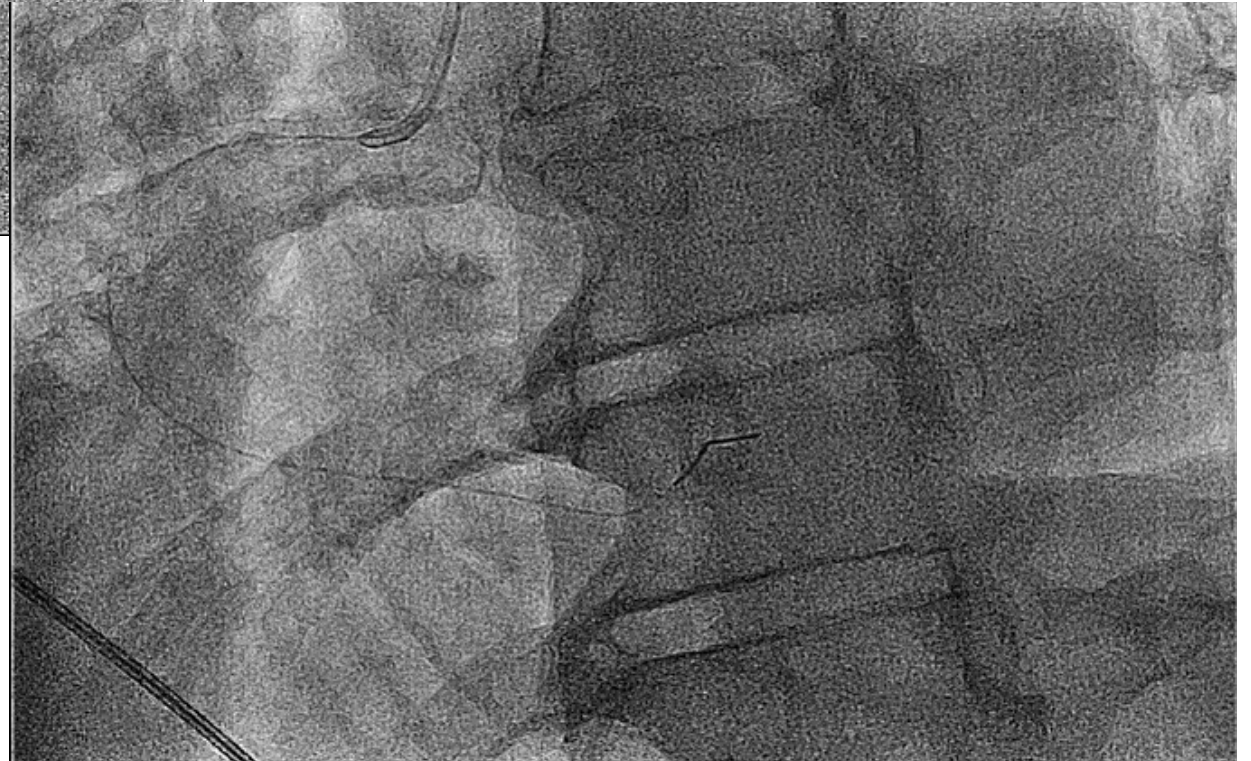

Perforation d'une branche auriculaire en fin de procédure





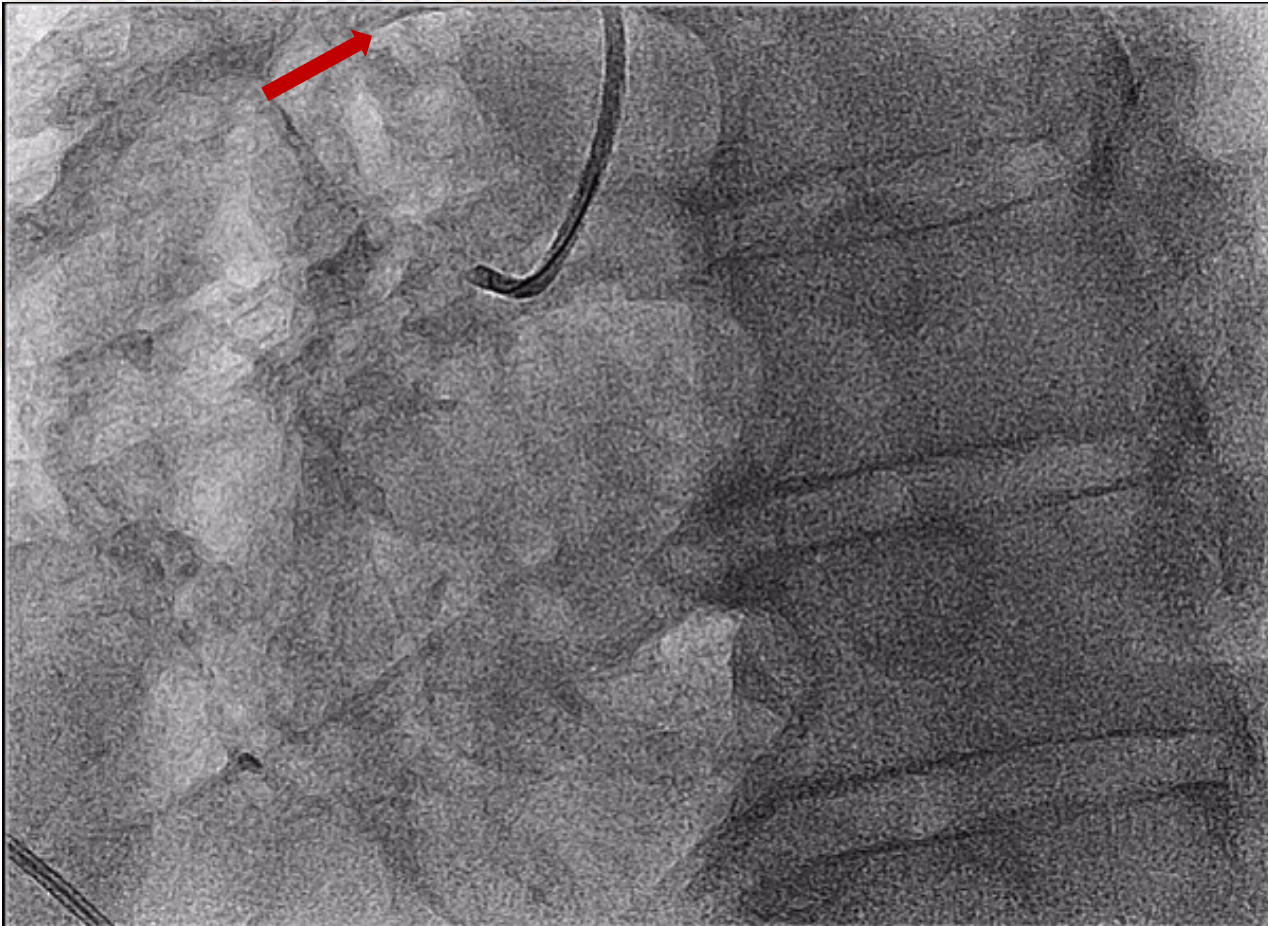

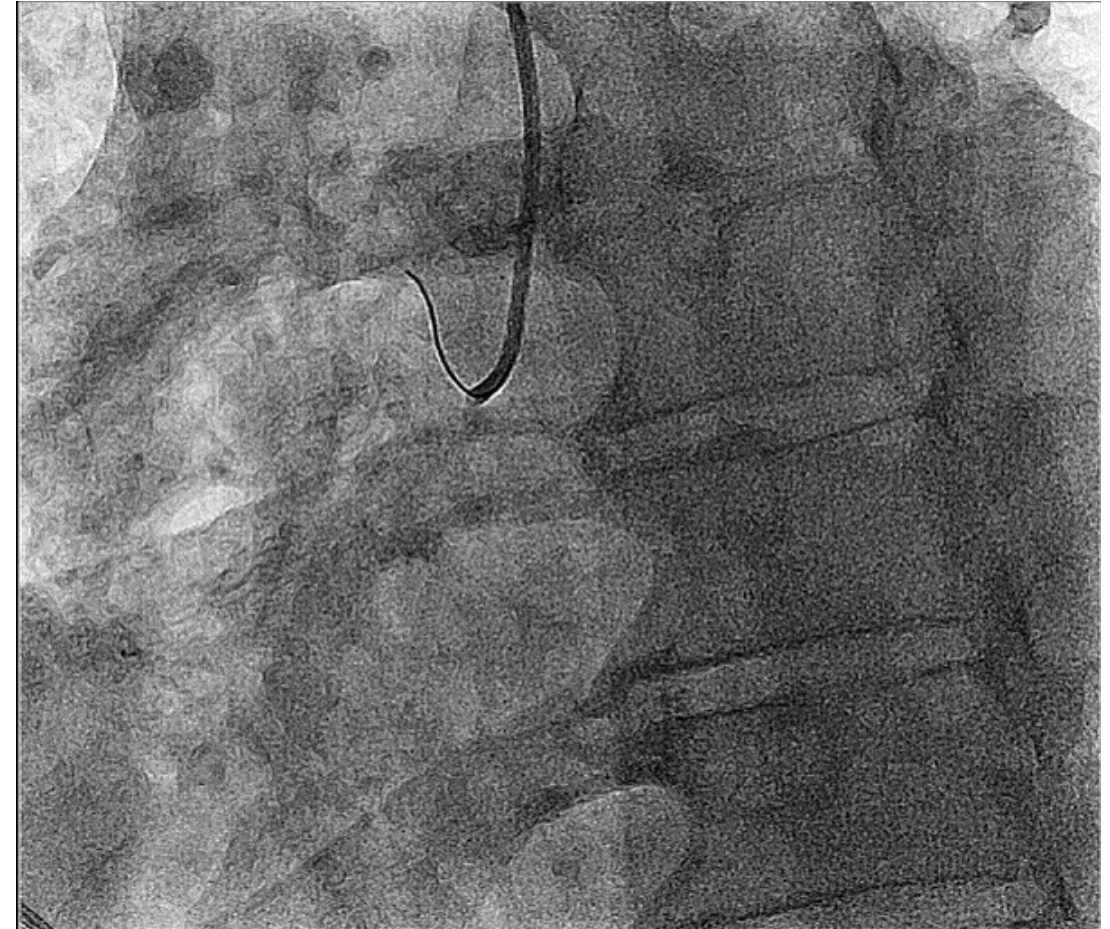

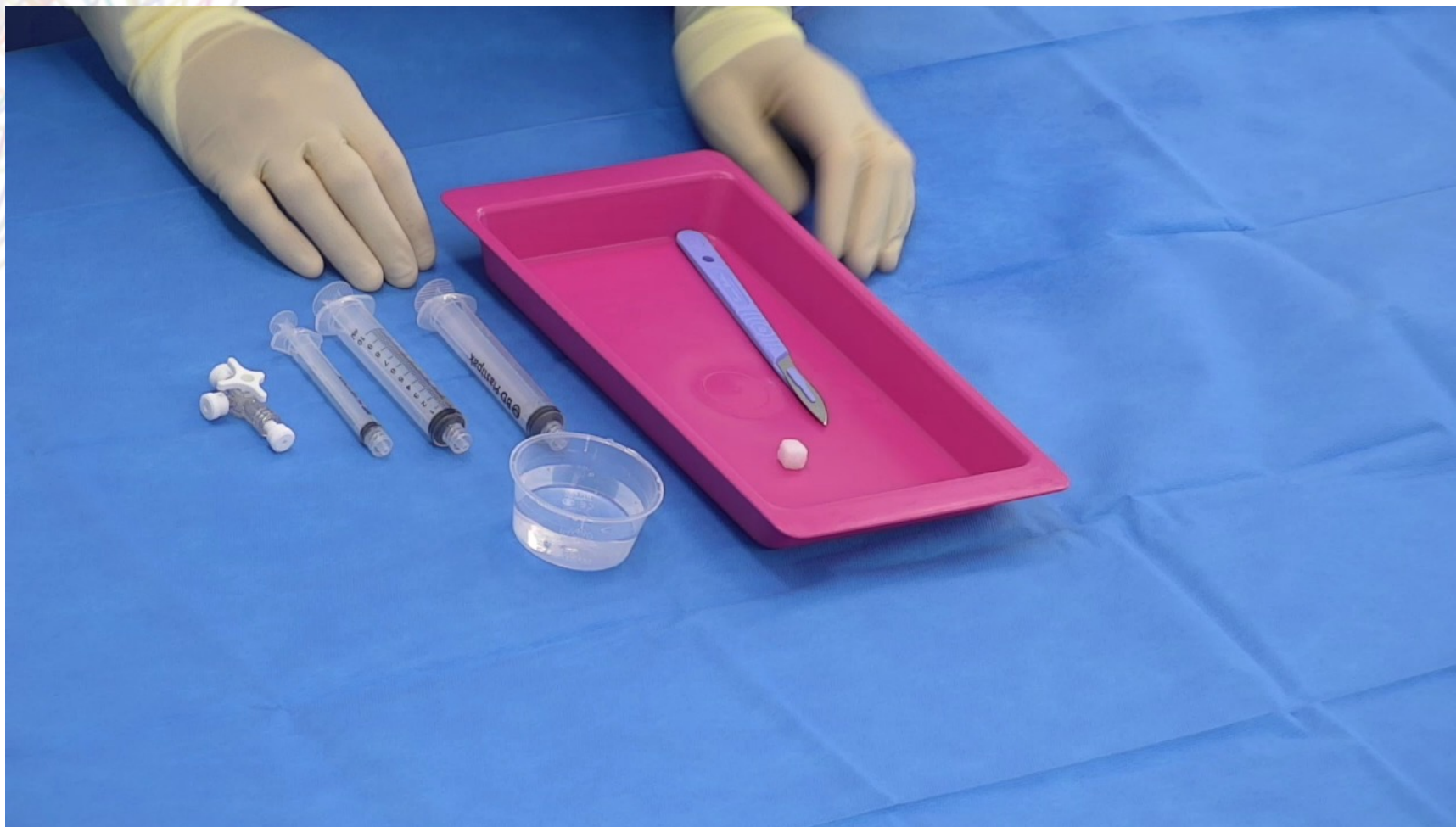

Embolisation au gelita tampon efficace



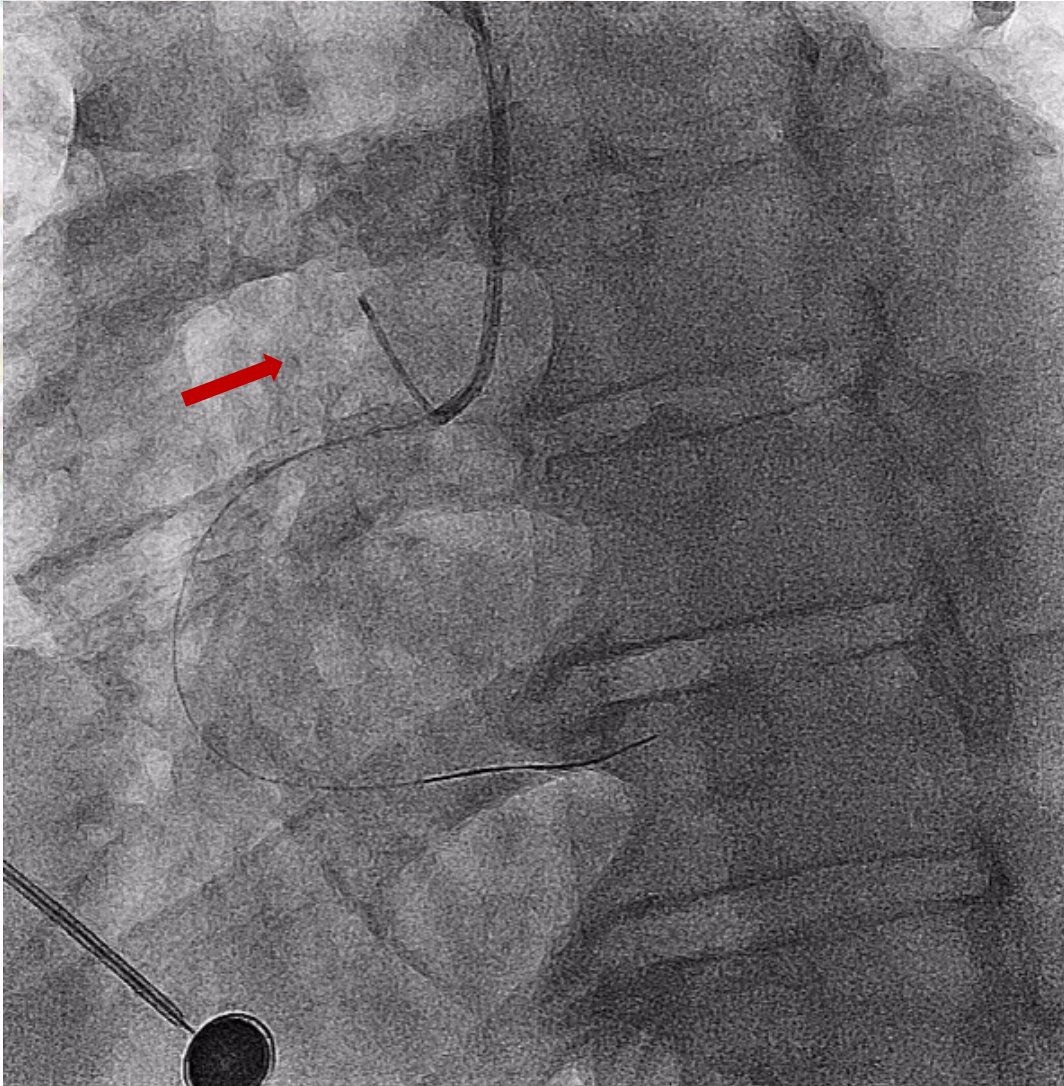

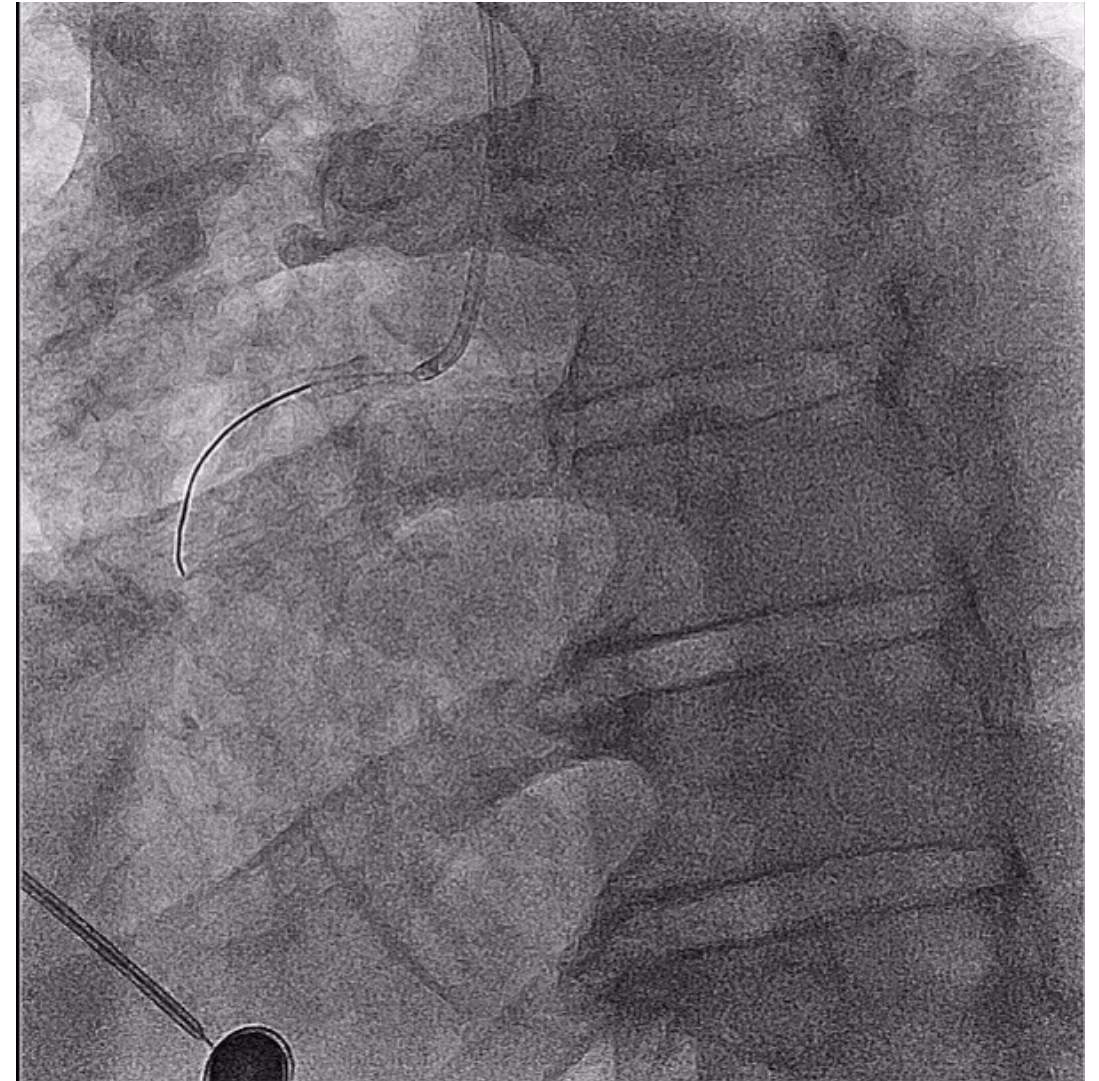

Rôle paramédical

Vigilance en salle

Installation voie d'abord

Capacités d'adaptation

Débrief

Restez vigilants !

